Immunohistochemical evaluation of lymphocyte types infiltrate into the canine seminomas

Hesaraki, S.*

Department of Pathology, Science and Research Branch, Islamic Azad University, Tehran, Iran.

Key words:

lymphocyte, seminoma, immunohistochemistry, canine.

Correspondence

Hesaraki, S. Department of Pathology, Science and Research Branch, Islamic Azad University, Tehran, Iran. Tel: +98(21) 65295125 Fax: +98(21) 65295125 Email: hesarakisaeed@yahoo.com

Received: 19 April 2011 Accepted: 27 August 2011

Introduction

Seminoma is frequently observed in human and canine testes (MacLachlan and Kennedy, 2002; Grieco et al., 2004). In the WHO classification of animal canine seminomas, these types of tumors are reported as having an intratubular or diffuse pattern (Kennedy et al., 1998, Grieco et al., 2007). Canine Seminomas, often developing in old dogs, are less aggressive than their human counterparts (Scully and Coffin, 1952; Benazzi et al., 1995; Grieco et al., 2004). Nevertheless, the low malignancy and low metastatic potential of most canine seminomas, together with their tendency to develop in older animals, has suggested to several authors that they usually represent the counterpart of human spermatocytic seminomas (DeVico et al., 1994; Maiolino et al., 2004; Grieco et al., 2007). Both canine and human seminomas are typically associated with leukocytic infiltration. Testicular seminoma is characterized by prominent lymphoid infiltrates that were predominantly T cells, but B cells were also identified as some follicular aggregates in tumoral parenchyma. T cells

Abstract:

BACKGROUNDS: Seminoma is frequently observed in human and canine testes especially in cryptorchids. Canine and human seminomas are typically associated with leukocytic infiltration. **OBJECTIVES:** We aimed to identify the type of lymphocytes that infiltrate to seminomas. **METHODS:** Tumor infiltrating lymphocytes were evaluated by immunohistological techniques in 5 dogs with diffuse seminoma. Routine pathological examination of these specimens showed diffuse seminoma with tumor infiltrating lymphocytes in all cases. **RESULTS:** Lymphocytes in seminomas were predominantly T cytotoxic (CD3+, CD8+) cells. These cells were distributed diffusely, but patchy around the vessels. B-cells were also identified as some rare single cells diffusely scattered in the tumoral parenchyma. **CONCLUSIONS:** The results of this study showed that the lymphocyte infiltrating cells are mainly T lymphocytes particularly CD8 cytotoxic type.

> were distributed diffusely with the predominance of the CD 8⁺ phenotype (Grieco et al., 2004). The presence of a large number of activated T cells, despite the complete absence of MHC I and MHC II antigens, is an Immunological paradox (Nouri et al., 1993). Some investigators believe that tumor infiltrating lymphocytes contain a high percentage of γ/δ T cells, ranging from 17.3 to 35.1%. γ/δ T cells often accumulate within the granulomatous inflammation of tumor tissues (Xia Zhao). In contrast to the distribution of T cells, B cells tended to accumulate and occasionally formed lymphoid follicles showing a phenotypic pattern of B cell antigens. This was comparable with secondary lymphoid follicles in lymphoid organs (Takashi et al., 1992).

Materials and Methods

The materials consisted of formalin-fixed paraffin embedded tissue blocks of five formalin fixed, testicular canine tumors, all of them diagnosed as diffuse seminomas. The tumors were derived from

Immunohistochemical Evaluation of Lymphocyte...

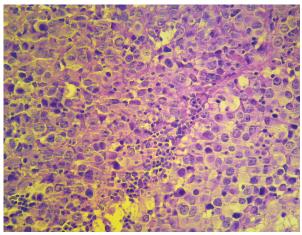

Figure 1. Diffuse seminoma. Leukocytic aggregate, mainly composed of lymphocytes, partly surrounding a fibrous tissue. (HE \times 400).

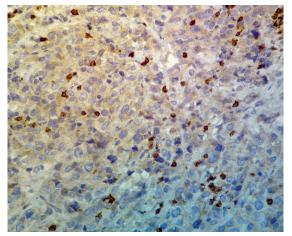

Figure 3. Diffuse seminoma. Immunolabelling for CD79a. B lymphocytes were detectable in the diffuse singly among neoplastic cells (IHC \times 450).

dogs ranging in age from 8 to 11 years old. Five micrometer sections from each block were prepared for Hematoxilin and Eosin (H&E) and also for immunohistochemical studies. Besides H & E, immunohistochemical staining was performed manually, using the avidin-biotin-complex procedure with the following antibodies: Immunoglobulin associated alpha molecule or CD79a (clone HM57; dilution 1:50, high temperature citrate buffer pretreatment; (DAKO); CD3 (polyclonal rabbit anti-human antibody; dilution 1:200); CD8 (polyclonal rabbit anti-human antibody; dilution 1:200). Staining intensity and distribution were reported as strongly or weakly positive; and as diffuse or focal.

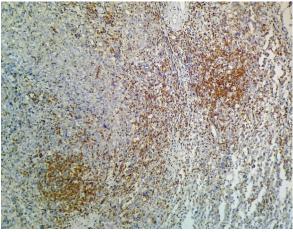

Figure 2. Diffuse seminoma. Immunolabelling for CD8. The majority of the infiltrating cells aggregated in the lymphoid patches and also scattered in the tumoral parenchyma (IHC \times 100).

Results

This study characterized lymphocytes infiltrating in 5 canine with diffuse seminomas. Antibodies were directed against CD79a, CD3 and CD8. Infiltrating lymphocytes were aggregated around vessels and also scattered singly among the neoplastic cells (Figure 1). The more profuse infiltrates often had the patchy aggregates of lymphocytes, without any obviously granulomatous inflammation. Immunohistochemically, all the samples showed generally similar results. Most of the infiltrating cells were strongly positive for CD3 and CD8 with patchy or diffuse pattern for both of them. Infiltrating cells were mainly T lymphocytes (CD3⁺), particularly of the CD8⁺ subset. Theses cells were aggregated in the lymphoid patches and also scattered in the tumoral parenchyma (Figure 2). B lymphocytes (CD79a⁺) were detectable as diffuse and singly among neoplastic cells. The rare scattered B cells were strongly positive for CD79a. Theses cells were not aggregated in the lymphoid patches, but singly scattered in the tumoral parenchyma (Figure 3).

Discussion

Focal aggregates of lymphocytes are a common feature in both canine and human seminomas. In the diffuse seminomas, infiltrating cells were localized at the periphery of the tumor, or around vessels, or randomly and singly scattered amongst the neoplastic cells. Similar findings were observed around the tubules in the intratubular cases. On the other hand, even in the purely intratubular cases, lymphocytes might partly aggregate around the neoplastic tubular structures (Bols et al., 2000). In this study, leukocytic aggregates were detected around the connective tissue and vascular structures. Then, in all cases, there were patchy patterns of infiltrated lymphocytes, besides their diffuse appearance. According to an immunohistological study in seminoma samples in dogs, almost all of the infiltrating leukocytes and tumor cells were positive for MHC I and only leukocytes were positive for MHC II antigens (Grieco et al., 2004). In the testis, which is an immunologically privileged area, immunological reactions against seminal cells may be triggered only when they spread out of the tubules (Bols et al., 2000). In fact, the seminiferous tubules are protected from immune attack by Fas ligand (FasL) molecules expressed by Sertoli cells (Bellgrau et al., 1995; Braendstrup et al., 2009). The presence of CD8⁺ lymphocytes, together with the large number of both infiltrating and neoplastic cells expressing MHC I, suggests that the lymphocytes mediate a cytotoxic reaction against the neoplastic cells. This hypothesis may underlie the favorable prognosis frequently associated with canine seminomas (Grieco et al., 2004). The total loss of basement membrane in diffuse seminomas may explain the random distribution of leukocytic aggregates in these cases (Benazzi et al, 1995). In human seminomas, leukocytic infiltrates were mainly composed of Tlymphocytes (Bell et al., 1987; Nakanoma et al., 1992; Cope et al., 1999). B lymphocytes were present in each infiltrate and are not a constant feature. Moreover, in the follicular infiltrates of B lymphocytes were centrally located, while T lymphocytes occupied the periphery (Nakanoma et al., 1992; Torres et al., 1997), in contrast with the findings of this study that the B lymphocytes were not centrally located and not in follicular formation, while T lymphocytes were similarly distributed as patchy or diffuse in the central and periphery regions. This study demonstrated that in canine seminomas, T lymphocytes with the CD8⁺ subset were the most frequently represented infiltrating cells. Similar findings were observed in human seminomas (Belletal., 1987; Nakanoma et al., 1992; Cope et al., 1999). Thus, the host reaction against neoplastic cells is mainly cytotoxic in canine seminomas. Reactions between malignant cells and the host immune system are believed to play an important role in regulating tumor cell growth, and lymphocytes found in neoplastic tissues are believed to exert this function (Nakanoma et al., 1992). Cellto-cell contact is essential for some phases of the immune response, including lysis of neoplastic cells by cytotoxic T lymphocytes (Tomita et al., 1993; Grieco, 2004). These considerations might explain the biological behavior seen in canine seminomas. which are not highly malignant and rarely metastasize. We consistently observed a significant number of CD3 and CD8 positive cells in leukocytic aggregate regions which also scattered diffusely. Moreover, neoplastic cells expressing CD79a, were recognized in rare scattered lymphocytes and not in leukocytic aggregate regions. These findings, associated with the prevalence of cytotoxic CD8⁺ lymphocytes, suggest that in canine seminomas inflammatory cells play an active anti tumoral role.

Acknowledgment

We are grateful to Dr Torbati (Pathologist of Pars Hospital) for immunohistochemistry processing.

References

- Bell, D.A., Flotte, T.J., Bhan, A.K. (1987) Immunohistochemical characterization of the seminoma and its inflammatory infiltrates. J. Human Pathol. 18: 510-520.
- Bellgrau, D., Gold, D., Selawry, H., Moore, J., Franzusoff, A., Duke, R.C. (1995) A role for CD95 ligand in preventing graft rejection. Nature. 337:630-632.
- Benazzi, C., Sarli, G., Preziosi, R., Marcato, P.S. (1995) Laminin expression in testicular tumors of the dog. J. Comp. Pathol. 102: 141-150.
- 4. Benazzi, C., Sarli, G., Preziosi, R., Marcato, P.S (1995) Laminin expression in testicular tumors of the

dog. J. Comp. Pathol. 102: 141-150.

- Bols, B., Jensen, L., Jensen, A., Braendstrup, O. (2000) Immunopathology of in-situ seminoma. Int. J. Experim. Pathol. 81: 210-217.
- Braendstrup, B., Bols, O., Jensen, I. (2009) Fas and fas-ligand expression in seminomatous testes. APMIS. 107: 431-436.
- Cope, N.J., McCullagh, P., Sarsfield, P.T.L. (1999) Tumor responding accessory cells in testicular seminoma: an immunohistochemical study. Histopathology. 34: 510-516.
- De Vico, G., Papparella, S., Di Guardo, G. (1994) Number and size of silver stained nucleoli (Ag-NOR clusters) in canine seminomas: correlation with histological features and tumor behaviour. J. Comp. Pathol. 100: 267-273.
- Grieco, M.V., Rondena, S., Romussi, D., Stefanello, Finazzi,M.(2004)Immunohistochemical characterization of the leucocytic infiltrate associated with canine seminomas. J. Comp. Pathol. 130: 278-284.
- Grieco, E.V, Riccardi, M., Rondena, V., Ciampi, Finazzi, M. (2007) Classical and spermatocytic seminoma in the dog: histochemical and immunohistochemical findings. J. Comp. Pathol. 137: 41-46.
- Kennedy, P.C., Cullen, J.M., Edwards, J.F., Goldschmidt, M.H., Larsen, S., Munson, L., et al.(1998) Histological Classification of Tumors of the Genital System of Domestic Animals. Washington DC, Armed Forces Institute of Pathology. p. 15-20.
- 12. Munson, L., Nielsen, S. (1998) Histological classifications of tumors of the genital system of domestic animals. In: World Health Organization International Histological Classification of Tumors of Domestic Animals. Armed Forces Institute of Pathology, Washington D.C. USA. 4: 17-18.
- Leendert, H.J., Looijenga, J., Oosterhuis, Wolter (1999) Pathogenesis of testicular germ cell tumors. J. Reprod. Fertil. 4: 90-100.
- MacLachlan, N.J., Kennedy, P.C. (2002) Tumors of the genital systems. In: Tumors in Domestic Animals, Meuten, D.J. (ed.). (4th ed.). Iowa State Press. Iowa, USA. p. 563-564.
- 15. Maiolino, P., Restucci, B., Papparella, S., Paciello, O., De Vico, G. (2004) Correlation of nuclear morphometric features with animal and human world health organization international histological classifications of canine spontaneous seminomas.

Vet. Pathol. 41: 608-611.

- 16. Nakanoma, T., Nakamura, K., Deguchi Fujimoto, J., Tazaki, H., Hata, J. (1992) Immunohistological analysis of tumour infiltrating lymphocytes in seminoma using monoclonal antibodies. Virchows Archiv. 421: 409-413
- Nouri, R.F., Hussain, R.T.D., Oliver, M., Handy, I., Bartkova, J.G., Bodmer. (1993) Immunohistological paradox in testicular tumors: The presence of a large number of activated T-cells despite the complete absence of MHC antigens. Eur. J. Cancer. 29: 1895-1899.
- Scully, R.F., Coffin, D.L. (1952) Canine testicular tumors with special references to their histogenesis, comparative morphology, and endocrinology. Cancer. 5: 592-605.
- Tomita, Y., Kimura, M., Tanikawa, T., Nishiyama, T., Morishita, H., Takeda, M., et al. (1993) Immunohistochemical detection of intercellular adhesion molecule (ICAM-1) and major histocompatibility complex class I antigens in seminoma. J. Urol.149: 659-663.
- 20. Torres, A., Casanova, J.F., Nistal, M., Regadera, J. (1997) Quantification of immunocompetent cells in testicular germ cell tumors.Histopathology.30:23-30.
- 21. Xia Zhao., Yu-Quan Wei., Yoshitaka Kariya., Keisuke Teshigawara., Atsushi Uchida. (1995) Accumulation of γ/δ T cells in human dysgerminoma and seminoma: roles in autologous tumor killing and granuloma formation. Immunol. Investig. 24:607-618.

مجله طب دامی ایران، ۱۳۹۱، دوره ۶، شماره ۱، ۳۲–۲۹

ارزیابی ایمینوهیستوشیمیایی انواع لنفوسیت هایی که به سمینوماهای سگ ارتشاح می یابند

سعيد حصاركي

گروه آسیب شناسی، دانشگاه آزاد اسلامی، واحد علوم و تحقیقات، تهران، ایران.

(دریافت مقاله: ۲۰ فروردین ماه ۱۳۹۰ ، پذیرش نهایی: ۵ شهریور ماه ۱۳۹۰)

چکیدہ

زمینه مطالعه: سمینوما بطور شایعی در بیضه انسان و سگ ها بخصوص افراد نهان بیضه دیده می شود. در تومورهای سمینومای انسان و سگ ها ارتشاح لکوسیت ها به طور بارزی صورت می گیرد. **هدف**: در این تحقیق مشخص شدن نوع سلول های لنفوسیت ارتشاحی به بستر تومور سمینوما اهمیت دارد. **روش کار**: ارزیابی ایمونو هیستو شیمیایی این لنفوسیت ها که در مورد پنج بلوک سمینومای منتشر دارای ارتشاح لنفوسیتی انجام گردید، آنتی بادی علیه مولکول های CD78، CD3، CD790 بروش ایمونو هیستو شیمان برده شد. **نتایج:** لنفوسیت های T بامشخصه مثبت بودن CD3 و CD8 در جمعیت لکوسیت های ارتشاحی بیشترین فراوانی رانشان دادند. این سلول هاضمن اینکه الگوی منتشر داشتند ولی بیشتر در اطراف عروق مجتمع بودند. هرچند، لنفوسیت های ارتشاحی بیشترین فراوانی رانشان دادند. این سلول هاضمن پارانشیم تومور دیده شد. **نتیجه گیری نهایی**: نتایج حاصل از این تحقیق نشان می دهد که سلول های لنفوسیت ارتشاحی به پارانشیم تومور سمینومای سری از می جومور کنور کرده مینان می دهد که سلول های انفوسیت ما می این می دور می می می می می می می می می از می دادند. این سلول ام خاص

واژه های کلیدی: لنفوسیت، سمینوما، ایمونو هیستوشیمی.

*)نویسنده مسؤول: تلفن: ۲۹۸۵۲۹۵۱۲۵ + مابر : ۲۹۸۵۲۹۵۱۲۵ +۹۸(۲۱) ۲۵۲۹۵۱۲۵ +۹۸(۲۱)