Iranian Journal of Veterinary Medicine Volume 13- Issue 03

Original Article
Online ISSN: 2252-0554

Effects of *Echinacea Purpurae* Extract on Testicular Ischemia/Reperfusion (I/R) Injury in Rat

Sadegh Motamedi¹, Ahmad Asghari², Alireza Jahandideh¹, Gholamreza Abedi¹, Pejman Mortazavi²

Abstract

BACKGROUND: Ischemia/reperfusion of tetsis is a male infertility condition which occurs because of oxidation demage. *Echinacea purpurea* extract (EPE) has antioxidant and protective effect.

OBJECTIVES: So, the main purpose of this research was to determine effects of EP extract on testicular ischemia/reperfusion (I/R) injury in rat.

METHODS: 50 adult Wistar rats were randomly allocated into five groups: group one as control, group two, 2 hour I/24 hours R period, group three, 1 hour I which after 1 hour of ischemia, rat was injected 25 mg/kg EPE and ischemia continued for an hour, then was followed by 24 hours R period. Groups 4 and 5 were similar to experiment 3, except rats were injected with 50 and 100 mg/kg of EPE, respectively. Then 24 hours later, the left testis was removed for histological and antioxidant enzyme activity including malondialdehyde (MDA), superoxide dismutase (SOD), glutathione peroxidase (GPx) and total antioxidant status (TAS).

RESUTLS: Based on the findings, MDA concentration was significantly elevated in I/R rat (P<0.05) while EPE diminished MDA concentration in I/R rat (P<0.05). SOD and GPx activity decreased in I/R rat (P<0.05). Injection of the of the EPE (25, 50 and 100mg/kg) increased SOD and GPx concentrations (P<0.05). There was significant fluctuation on TAS in EPE treated groups in comparision to the control group (P>0.05). Seminiferous tubules degenerated and few spermatocytes were observed in testis tubules of the I/R rat. EPE (50 and 100mg/kg) improved testis characteristics in experimental I/R-induced rat in which normal spermatocyte in seminiferous tubules was observed.

CONCLUSIONS: These results suggested EPE has protective effect against against testicular I/R.

KEYWORDS: Echinacea purpurae, ischemia, rat, reperfusion, testis

Correspondence

Ahmad Asghari, Department of Veterinary Surgery, science and Research Branch, Islamic Azad University, Tehran,

Iran. Tel: 021 44868560, Fax: 021 448665179

Received: 2019-02-03 Accepted: 2019-04-17

Copyright © 2019. This is an open-access article distributed under the terms of the Creative Commons Attribution- 4.0 International License which permits Share, copy and redistribution of the material in any medium or format or adapt, remix, transform, and build upon the material for any purpose, even commercially.

How to Cite This Article

Motamedi, S., Asghari, A., Jahandideh, A., Abedi, G., & Mortazavi, P. (2019). Effects of Echinacea purpurae extract on testicular ischemia/reperfusion (I/R) injury in rat. Iranian Journal of Veterinary Medicine, 13(3), 303-313.

Department of Veterinary Surgery, Science and Research Branch, Islamic Azad University, Tehran, Iran.

²Department of Veterinary Pathology, science and Research Branch, Islamic Azad University, Tehran, Iran

Introduction

One of the emergency conditions in male infertility is testicular torsion (Taati et al. 2016). Testicular torsion needs early identification and surgical operation to prevent further damage to the testis, subfertility and infertility (Ranade et al. 2011). It is reported ischemia/reperfusion (I/R) injury leads to germ cells loss and disruption of the seminiferous epithelium (Taati et al. 2012). The main treatment for correction of testicular torsion is surgery to detorsion spermatic cord and re-establishing testis blood circulation (Asghari et al. 2016). During the long testicular torsion oxidation damage affects testis by production of the reactive oxygen species (ROS) (Asghari et al. 2016). Testis and spermatozoa contain higher fatty acids levels which are vulnerable to the ROS (Wei et al. 2011). Excessive generation of the ROS interacts with lipids, proteins and nucleic acids which has adverse effect on cell function and damage (Yuluğ et al. 2013). Testis has high cell metabolism such that excessive ROS production weakens antioxidant capacity (Tuglu et al. 2015). Malondialdehyde (MDA) is the end product of lipid peroxidation and increased MDA level has adverse effect on sperm fertility (Ghiasi Ghalehkandi, 2014). Glutathione peroxidase (GPx) is peroxidase enzyme and protects sperm from lipid peroxidation and oxidative damage (Hsieh et al. 2006; Lee et al. 2012).

Today, there is growing interest in the application of medical plants due to their medicinal properties (Mansouri and Abdennour, 2011). Echinacea purpurea (EP) is a herbal medicine belonging to the Asteraceae (Compositae) family and contains bioactive metabolites including lipophilic, alkamides, caffeic acid and polysaccharides

(Bayramoglu et al. 2011). Caffeic acid is the main bioactive component of the EP which has anti-inflammatory, antivirus, anticancer and antiandrogenic activities (Rezaie et al. 2013). Also, it is used for pain relief and wound healing (Rezaie et al. 2013). In folk medicine, it is used in in bacterial and viral infections (Barnes et al. 2005). Echinacea has antioxidant and free radical scavenging properties (Bayramoglu et al. 2011). It is reported, administration of the 50 and 100 mg/ kg EP reduced MDA and amplified SOD and CAT levels on experimental renal I/R injury in the rats (Bayramoglu et al. 2011). Recently, Awaad et al. (2017) reported administration of the hinacea purpurea extract (EPE) (30 mg/kg) protects against magnetic nanoparticles intra-testicular injection-induced toxicity. Also, EPE (100 mg/kg) has protective role against Gama-irradiation on hepatic and testicular in rat (Ahmed et al. 2017). Also, the EP stimulates T-cell, lymphocytic and cy-tokine production in Arsenic-induced hepatic toxicity (Rezaie et al. 2013). Even though the correlationwith antioxidant activity of the EP has been reported, there is no previous research on effect of the EPE on testicular IR injury in rats. So, the main purpose of this reseach was to investigate effects of the EPE on testicular ischemia/reperfusion (I/R) injury in rat.

Material & Methods

Animals

Fifty healthy mature male Wistar rats (250 ± 20 g) were obtained from Razi Vaccine and Serum Research Institute (Tehran, Iran). Rats were provided commercial chow pellets and fresh water. Animals were kept in laboratory one week prior to experiments. All

experimental procedures were carried out in accordance with the Guide for the Care and Use of Laboratory Animals to Investigate Experimental Pain in Animals (Zimmermann 1983). Each animal was used only once and killed immediately after the experiment.

Drugs

Pure sample of the EPE (Sigma Aldrich, UK; CAS Number 90028-20-9) and assay kits of MDA, SOD and GPx (Randox Laboratories Ltd., Crumlin, Antrim, United Kingdom) were purchased. The doses for the EPE were selected based on the pilot study (un-published data) and previous report (Rezaie et al. 2013; Ahmed et al. 2017; Motamedi et al. 2017).

Experimental protocol

Intraperitoneal injection of ketamine hydrochloride (60 mg/kg) and xylazine hydrochloride (10 mg/kg) was used for surgical procedures under anesthesia, then experimental testicular IR was created (Koksal et al. 2013). A midline longitudinal incision was made for access to both testes. Torsion was created through twistings the left testes 720° in counter clockwise direction and preserved through fixing the testes to scrotum with a 6-0 nylon suture passing by the tunica albuginea and dartos. Two hours later, suture was removed, left testes were detorted and replaced with scrotum reperfusion continued for 24 h (Sahin et al. 2005). During the surgery, heating pad was used to keep body temperature connstant, then after surgery, the incision was closed. Group 1 was kept as control with no surgery. Group 2 was subjected to 2h I/24 h R period. Group 3 was subjected to 2 h I which after 1 h of ischemia, rat was i.p. injected with 25 mg/kg EPE and ischemia continued for an hour, then followed by 24 h R period. In group 4 rat was subjected to 2 h I which after 1 h of ischemia, rat was i.p.

injected with 50 mg/kg EPE and ischemia continued for an hour, then followed by 24 h R period. In group 4 rat was subjected to 2 h I which after 1 h of ischemia, rat was i.p. injected with 100 mg/kg EPE and ischemia continued for an hour, then followed by 24 h R period. The doses for EPE were selected based on the pilot study (un-published data) and previous report (Awaad et al. 2018). After 2 h of I, the suture was removed and left testis was detorted and replaced in scrotum for 24 h of reperfusion. At the end of the study, rats were euthanized (pentobarbital 300 mg/kg, i.p.), peritoneum opened and left testis was removed. The testicle was divided into two halves by a sagittal section, one half was fixed in Bouin's solution, the second half was stored at -80 °C for the biochemical analysis (Fakouri et al. 2017). The right testis was removed as control for histological investigations.

Tissue processing

The tissue was fixed in Bouin's solution (2.5 mL 7% formaldehyde, 2.65 mL glacial acetic acid and 7.5 mL saturated picric acid), post-fixed in 70% alcohol and fixed in paraffin blocks. A 5µm tissue section was obtained, deparaffinized and stained using hematoxyline eosin. The testicular tissue was observed with standard light microscopy by a sole observer 14. A 5µm thickness tissue section was taken and stained with hematoxylin and eosin [H & E]. The testis sections were graded numerically to assess the degree of seminiferous tubule injury according to the method of Johnsen (1971) as (1) neither germ cells nor Sertoli cells present, (2) no germ cells present, (3) only spermatogonia present, (4) only a few spermatocytes present, (5) no spermatozoa or spermatids present but many spermatocytes present, (6) only a few spermatids present, (7) no spermatozoa but many spermatids present, (8) only a few spermatozoa present, (9) many spermatozoa present but disorganized spermatogenesis and (10) complete spermatogenesis and perfect tubules.

Antioxidant activity

The tissue MDA level was determined with a maximum absorption at 532 nm (Placer et al. 1966). The GPx level was measured in absorbance of 340nm (Paglia and Valentine, 1967). The GPx activity was expressed as U/mg tissue. Tissue SOD activity was measured according to the method of Paoletti and Mocali (Paoletti and Mocali, 1990). The SOD activity was expressed as nmol/g tissue. Nicotinamide adenine dinucleotide oxidation was measured at 340nm and expressed as U/mg tissue. The total antioxidant status detecting kit was obtained on the basis of suppression in color production which was measured at 600nm and expressed as mmol/ml (Miller et al. 1993).

Statistical analysis

The parametric data was analyzed by oneway analysis of variance (ANOVA) using SPSS 24.0 and expressed as mean values \pm

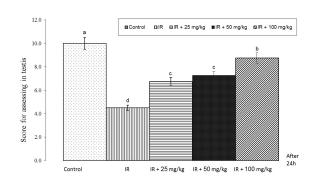

Figure 1. Histological score for assessing testis associated with seminiferous tubules injury in EPE injection followed by I/R rat. Different letters (a-d) indicate significant differences between treatments (P<0.05).EPE: Echinacea purpurae extract.

standard error of mean (SEM). The differences between groups were analysed using Duncan Multiple Range Test. The histopathological scores were analysed by KruskaleWallis test. P<0.05 was considered as significant difference between groups.

Results

As seen in Fig. 1, I/R group had higher testis damage compared to the other groups (P<0.05). The control and sham groups have the least testis damage (P>0.05). A dose dependent difference was detected on testis damage grade in EPE treated groups in com-

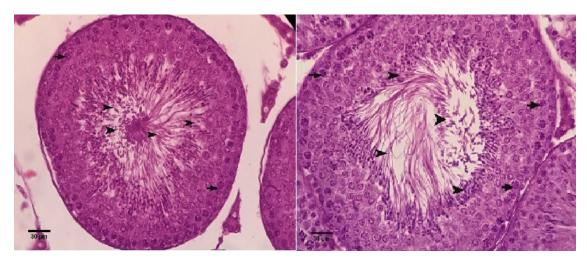

Figure 2. Testis section of left testis in control rats showing normal seminiferous tubules (Arrow) and interstitial cells (Arrow head) between tubules (Left). Testis section of right testis in control rats showing normal seminiferous tubules with spermatogonia (black arrow), spermatocyte (black arrow head) and many spermatozoa (white arrow) (Right) (H&E). H & E: hematoxylin and eosin.

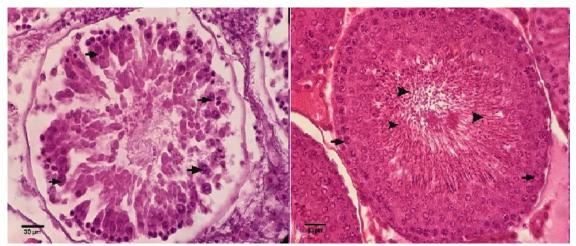

Figure 3. Testis section of left testis in I/R rats showing degenerated seminiferous tubules (arrow) and loss of spermatogenesis (H&E) (Left) and testis section of right testis in I/R rats showing normal seminiferous tubules (Arrow) and interstitial cells (Arrow head) between tubules (H&E) (Right). H & E: hematoxylin and eosin.

parision with I/R group (P<0.05). No difference was observed between 25 and 50 mg/kg of the EPE (P>0.05).

Effect of various EPE on tissue MDA, SOD and GPx levels in experimental testicular I/R-induced rat is presented in Table 1. As seen, testicular MDA levels significantly increased in I/R rat (P<0.05) while i.p injection of the EPE (25, 50 and 100 mg/kg) normalized I/R-induced MDA (P<0.05). Experimental I/R significantly decreased SOD and GPx activity in comparision to control group

(P<0.05). Injection of the of the EPE (25, 50 and 100 mg/kg) significantly increased SOD and GPx activity (P<0.05). No significant difference was detected on TAS in EPE treated groups compared to the control group (P>0.05).

According to the data, left and right testis section of control rats had shown normal seminiferous tubules and spermatogenesis with spermatocytes, sertoli and spermatozoa (Fig. 2).

As seen in Fig. 3, seminiferous tubules de-

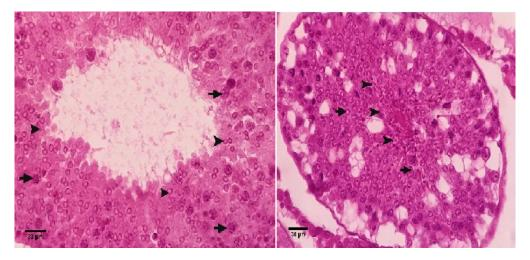

Figure 4. Testis section of left testis in the EPE (25 mg/kg) followed by I/R rats showing seminiferous tubules (Arrow) with few spermatocyte and interstitial cells (Arrow head) between tubules (Left) and testis section of right testis in the EPE (25 mg/kg) followed by I/R rats showing normal seminiferous tubules (Arrow) and interstitial cells (Arrow head) between tubules (H&E) (Right). H & E: hematoxylin and eosin. EPE: Echinacea purpurae extract.

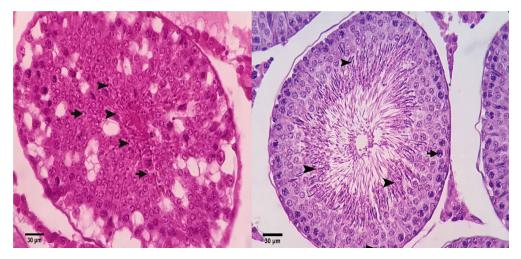

Figure 5. Testis section of left testis in the EPE (50 mg/kg) followed by I/R rats showing seminiferous tubules (Arrow) with few spermatocyte and interstitial cells (Arrow head) between tubules (Left) and testis section of right testis in the EPE (50 mg/kg) followed by I/R rats showing normal seminiferous tubules (Arrow) and interstitial cells (Arrow head) between tubules (H&E). H & E: hematoxylin and eosin. EPE: Echinacea purpurae extract.

generation and loss of spermatogenesis with few spermatocytes were detected in left degenerated testis tubules in I/R injur rat. However, no significant effect was observed on right testis (Fig. 3, right).

Seminiferous tubules degenerated and loss of spermatogenesis with few spermatocytes was detected in degenerated in i.p injection of the EPE (25 mg/kg) followed by I/R injury rats (Fig. 4, left). However, no significant effect was observed on right testis (Fig. 4,

right).

In this study, i.p administration of the EPE (50 mg/kg) followed by I/R improved testis characteristics with few normal seminiferous tubules and spermatocyte in seminiferous tubules in I/R injury rat (Fig. 5).

According to the Fig. 6, injection of the EPE (50 mg/kg) improved testis characteristics with few normal seminiferous tubules and spermatocyte in seminiferous tubules in experimental I/R-induced rat.

Table 1. Effect of different levels EPE on tissue values of Malondialdehyde, Superoxide dismutase, Glutathione peroxidase and total antioxidant status in experimental testicular I/R-induced rat

Group	MDA (nmol/g tissue)	SOD (U/mg tissue)	GPx (U/mg tissue)	TAS (mmol/ml)
Control	99.51 ±8.54 ^d	4.32 ± 0.25 a	$4.67 \pm 0.67~^{\rm a}$	13.11 ± 1.85
I/R	$176.80 \pm 9.27^{\mathrm{a}}$	$1.14 \pm 0.14^{\text{ d}}$	$2.22 \pm 0.56^{\text{ d}}$	11.09 ± 1.47
EPE (25 mg/kg)	$168.44 \pm 8.33~^{\text{b}}$	1.89 ± 0.34 $^{\circ}$	3.69 ± 0.84 $^{\rm c}$	11.45 ± 1.77
EPE (50 mg/kg)	$131.12 \pm 9.30 \; ^{\text{b}}$	2.51 ± 0.27 $^{\rm c}$	3.59 ± 0.36 $^{\rm c}$	12.21 ± 1.25
EPE (100 mg/kg)	125.32 ± 8.10 $^{\circ}$	3.26 ± 0.44 $^{\rm b}$	$4.11\pm0.29~^{\rm b}$	12.84 ± 1.48

EPE: *Echinacea purpurae* extract, MDA: malondialdehyde, SOD: superoxide dismutase, GPx: glutathione peroxidase, TAS: total antioxidant status, I/R: ischemia/reperfusion. Different letters (a-d) indicate significant differences between treatments (P<0.05).

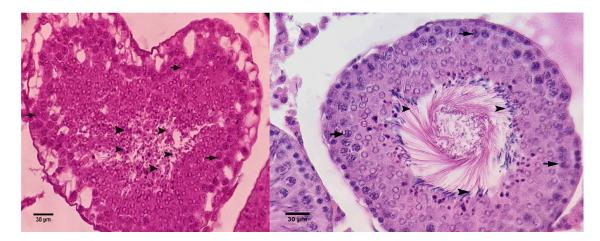

Figure 6. Testis section of left testis in the EPE (100 mg/kg) followed by I/R rats showing many normal seminiferous tubules (arrow) (H&E) (Left) with few spermatocyte (Arrow head) and testis section of right testis in the EPE (100 mg/kg) followed by I/R rats showing normal seminiferous tubules (Arrow) and interstitial cells (Arrow head) between tubules (H&E). H & E: hematoxylin and eosin. EPE: Echinacea purpurae extract.

Discussion

In the current study, untreated rats that were subjected to ischemia for 2 h followed by 24 h reperfusion and revealed testicular injury with apparent seminiferous tubular necrosis. In I/R rat seminiferous tubules degenerated and few spermatocytes were observed. The 50 and 100 mg/kg of the EPE improved testis characteristics with normal seminiferous tubules were observed in experimental I/R-induced rat.

Several medical properties were reported for the EP including antifungal, antibacterial, antiinflammatory, antioxidant and wound healing properties (Nematalla et al. 2011). Echinacea extract has protective effects on the liver against cyproterone acetate and mentioned antioxidant properties of the EP induced these effects (Nematalla et al. 2011).

It is well documented I-followed by R has adverse effects on germ cell loss and disruption of the seminiferous epithelium in the testis (Ranade et al. 2011). The ROS such as superoxide anions, singlet oxygen and hydrogen peroxide has negative adverse role in the testicular I/R injury (Kheradmand et

al. 2011). In the physiologic condition, antioxidant mechanisms scavenge produced free radicals while in the oxidative stress condition, imbalance occurs between ROS and scavenge free antioxidants (Agarwal et al. 2014). Ischemia increases in intracellular hypoxanthine as a result of ATP breakdown and during R, xanthine oxidase converts hypoxanthine and superoxide radicals (Agarwal et al. 2014). The GPx and CAT are the first line of cellular defense against oxidative stress (Agarwal et al. 2014). During testicular torsion and detorsion inversly enhanced ROS indicates lipid peroxidation. Testicular cell membranes are rich in polyunsaturated fatty acids and are vulnerable to oxidative injury (Ma et al. 2018). So, oxidative stress inhibitors or increase in anti-oxidant enzymes level has beneficial effect on testicular IR injury (El-Shahat et al. 2012). In this regard, reported Caffeic Acid derivatives, and polysaccharide fractions from EP have strong antioxidative effects (Newair et al. 2017). Based on the literature, antioxidant protective effects have been reported for the EPE (Ahmed et al. 2017). In our recent study, 50 and 100 mg/ kg of the EPE improved sperm count and mobility in I/R injury rat (Motamedi et al. 2017). Oral administration of EPE (100 mg/ kg for 8 weeks) before exposure to Gamma rays increased GPx, SOD and CAT in the rat liver and testes. The echinacoside and caffeic acid content of the EP are potent scavengers of free radicals which protect cell form oxidation and cellular membrane destruction (Farombi et al. 2010). Also, Bayramoglu et al. (2011) revealed EP decreased liver enzymes, inflammatory cell infiltration, necrosis in hepatic and liver. Based on the findings of the current study, MDA levels increased in I/R rat while EPE in a dose dependent manner decreased I/R-induced MDA. Experimental I/R decreased SOD and GPx activity in comparision to control group. Injection of the of the EPE (25, 50 and 100mg/kg) increased SOD and GPx activity. Under normal conditions, free radicals are produced, and their effects are counterbalanced by way of their own antioxidant mechanisms, including enzymatic and non-enzymatic antioxidant systems (Farombi et al. 2010). Intracellular glutathione is the major buffer of the cellular redox status that acts against reactive species (Ahmed et al. 2017). Despite the well documented medical properties of the Echinacea species (E. angustifolia, E. pallida, and E. purpurea), it is reported EP has higher antioxidant activity among the other Echinacea species (Bayramoglu et al. 2011). So, because of that, in the current study we used EPE to determine its possible protective effects on experimental I/R injury in rat. Aromatic ring in Caffeic acid enhances its antioxidant efficacy against antioxidant radical scavenging (Newair et al. 2017). Caffeic acid has strong antimicrobial, anti-inflammatory, antineoplastic and antioxidant activity which decrease the oxidative damage (Arena et al.

2017). Caffeic acid (10 µmol) blocks the production of ROS and inhibits lipid peroxidation and suppresses oxidative stress (Newair et al. 2017). Caffeic acid has protective effect on spinal cord I/R injury in rabbits. In conclusion ROS elicits the apoptosis in testicular germ cells in IR injury (Arena et al. 2017). These results suggested the EPE has protective effect against against testicular I/R. Based on the literature, there was no similar report to compare results of the current paper with it. We think further researches are needed to determine direct cellular and molecular action of the EPE against I/R injury.

Acknowledgment

Hereby, we would like to thank the Faculty of Veterinary Medicine, Science and Research Branch, Islamic Azad University, Tehran, Iran.

Conflicts of Interest

The author declared no conflict of interest.

References

Agarwal, A., Durairajanayagam, D., Halabi, J., Peng, J., Vazquez-Levin, M. (2014) Proteomics, oxidative stress and male infertility. Reprod Biomed Online. 29(1):32-58. https://doi.org/10.1016/j.rbmo.2014.02.013

Ahmed, A.G., Abdelaziz, N., El-Shennawy, H.M., El shahat, A.N., Hamza, R.G. (2017) The role of Echinacea extract to protect the damage effects of gamma radiation on some biochemical constituents in male albino rats. Indian J Anim Res. 51 (2): 263-268. https://doi.org/10.18805/ijar.9647

Arena, S., Iacona, R., Antonuccio, P., Russo, T., Salvo, V., Gitto, E., Impellizzeri, P., Romeo, C. (2017) Medical perspective in testicular ischemia reperfusion injury (Review). Exper Therap Med. 13: 2115-2122. https://doi.org/10.3892/etm.2017.4289

- Asghari, A., Akbari, G., Meghdadi, A., Mortazavi, P. (2016) Effects of melatonin and metformin co-administration on testicular ischemia/reperfusion injury in rats. J Pediatr Urol. 12(6):410. e1-. e7. https://doi.org/10.1590/S0102-865020160060000008
- Asghari, A., Akbari, G., Meghdadi, A., Mortazavi, P. (2016) Protective effect of metformin on testicular ischemia/reperfusion injury in rats. Acta Cirurgica Brasileira.31(6):411-6. https://doi.org/10.1590/S0102-865020160060000008
- Awaad, A., Adly, M.A., Hosny, D. (2017) Histological and histopathological studies on the protective role of *Echinacea purpurea* extract after intra-testicular injection of magnetic nanoparticles in male albino rats. J Histotechnol. https://doi.org/10.1080/01478885.2017.1369210
- Awaad, A., Adly, M.A., Hosny, D. (2018) Spleen immunotoxicities induced by intra-testicular injection of magnetic nanoparticles and the role of *Echinacea purpurea* extract: a histological and immunohistochemical study. J Histotechnol. 1-17 https://doi.org/10.1080/01478885.2017.1369210
- Bayramoglu, G., Kabay, S., Ozden, H., Ustuner, M.C., Uysal, O., Bayramoglu, A., Senturk, H., Güven, G., Ozbayer, C., Kutlu, A., Ustuner, D., Canbek, M. (2011) The effect of Echinacea on kidney and liver after experimental renal ischemia/reperfusion injury in the rats. Afr J Pharm Pharmacol. 5(13): 1561-1566.
- El-Shahat, M., El-Abd, S., Alkafafy, M., El-Khatib, G. (2012) Potential chemo¬prevention of diethylnitrosamine-induced hepatocarcinogene¬sis in rats: myrrh (*Commiphora molmol*) vs. turmeric (*Curcuma longa*). Acta Histochem.114(5):421-8. https://doi.org/10.1016/j.acthis.2011.08.002
- Fakouri, A., Asghari, A., Akbari, G., Mortazavi, P. (2017) Effects of folic acid administration on testicular ischemia/ reperfusion injury in rats. Acta Cir Bras. 32(9):755-766. PMID: 29019593 https://doi.org/10.1590/s0102-865020170090000008
- Farombi, E.O., Adedara, I.A., Ebokaiwe, A.P., Teberen, R., Ehwerhemuepha, T. (2010) Nigerian bonny light crude oil disrupts antioxidant

- systems in the testes and sperm of rats. Arch Environ Contam Toxicol. 59: 166–174. PMID: 20037784 https://doi.org/10.1007/s00244-009-9443-3
- Ghiasi Ghalehkandi, J. (2014) Garlic (Allium sativum) juice protects from semen oxidative stress in male rats exposed to chromium chloride. Anim Reprod. 11(4): 526-532.
- Hsieh, Y., Chang, C., Lin, C. (2006) Seminal malondialdehyde concentration but not glutathione peroxidase activity is negatively correlated with seminal concentration and motility. Int J Biol Sci. 2:23-29.
- Johnsen, S. (1970) Testicular biopsy score count—a method for registration of spermatogenesis in human testes: normal values and results in 335 hypogonadal males. Hormone Res Paediatr. 1(1):2-25.
- Kheradmand, A., Dezfoulian, O., Tarrahi, M.J. (2011) Ghrelin attenuates heat-induced degenerative effects in the rat testis. Regul Peptides. 167(1):97-104.
- Koksal, M., Oğuz, E., Baba, F., Eren Ali, M., Ciftci, H., Demir, M.E., Kurcer, Z., Take, G., Aral, F., Ocak, A.R., Aksoy, N., Ulas, T. (2012) Effects of melatonin on testis histology, oxidative stress and spermatogenesis after experimental testis ischemia-reperfusion in rats. Eur Review Med Pharmacol Sci. 16: 582-588. PMID: 22774397
- Lee, B., Jung, J., Kim, H. (2012) Assessment of red onion on antioxidant activity in rat. Food Chem Toxicol. 50: 3912-3919. https://doi.org/10.1016/j.fct.2012.08.004
- Ma, Q., Shao, H., Feng, Y., Zhang, L., Zhang, L., Li, P., Hu, X., Ma, Z., Lou, H., Zeng, X., Luo, G. (2018) A new bioluminescent imaging technology for studying oxidative stress in the testis and its impacts on fertility. Free Radical Biol Med. 124: 51-60. https://doi.org/10.1016/j. freeradbiomed.2018.05.080
- Mansouri, O., Abdennour, C. (2011) Evaluation of the therapeutic efficiency of raw garlic on reproduction of domestic rabbits under lead induced toxicity. Ann Biol Res. 2:389-393.
- Miller, N.J., Rice-Evans, C., Davies, M.J., Gopina-

- than, V., Milner, A. (1993) A novel method for measuring antioxidant capacity and its application to monitoring the antioxidant status in premature neonates. Clin Sci (Lond). 84:407-412. PMID: 8482045
- Motamedi, S., Asghari, A., Jahandideh, A., Abedi, G., Mortazavi, P. (2017) Effects of *Echinacea purpurae* Extract on sperm characteristics and hematology following testicular ischemia/reperfusion (I/R) injury in rat. Crescent J Med Biol Sci. In the press.
- Newair, E,F., Abdel-Hamid, R., Kilmartin, P.A. (2017) Electrochemical determination of the antioxidant activity in echinacea purpurea roots using square wave voltammetry. Electrochem. Polyphenol. 29(1):1-11. https://doi.org/10.1002/elan.201600753
- Paglia, D.E., Valentine, V.N. (1967) Studies on the quantitative and qualitative characterization of erythrocyte glutathione peroxidase. J Lab Clin Med. 70:158-169. PMID: 6066618
- Paoletti, F., Mocali, A. (1990) Determination of superoxide dismutase activity by purely chemical system based on NAD(P)H oxidation. Methods Enzymol 186: e209-20. PMID: 2233293
- Placer, Z.A., Cushman, L.L., Johnson, B.C. (1966) Estimation of product of lipid peroxidation (malondialdehyde) in bio-chemical systems. Anal Biochem. 16:359-364.
- Ranade, A.V., Tripathi, Y., Rajalakshmi, R., et al. (2011) Effect of vitamin E administration on histopathological changes in rat testes following torsion and detorsion. Singapore Med J. 52(10):742-6.
- Rezaie, A., Fazlara, A., haghi Karamolah, M., Shahriari, A., Najaf Zadeh, H., Pashmforosh, M. (2013) Effects of *Echinacea Purpurea* on hepatic and renal toxicity induced by diethylnitrosamine in rats. Jundishapur J Nat Pharm Prod. 8: 60-4.
- Sahin, Z., Bayram, Z., Celik-Ozenci, C., Akkoyunlu, G., Seval, Y., Erdogru, T., Ustunel, I., Baykara, M., Demir, R. (2005) Effect of experimental varicocele on the expressions of Notch 1, 2, and 3 in rat testes: an immunohistochemical study. Fertil Steril. 83(1):86-94. https://doi.org/10.1016/j.fertnstert.2004.09.006

- PMID: 15652892
- Taati, M., Moghadasi, M., Dezfoulian, O, et al. The effect of ghrelin pretreatment on epididymal sperm quality and tissue antioxidant enzyme activities after testicular ischemia/reperfusion in rats. J Physiol Biochem.;68(1):91-7. https://doi.org/10.1007/s13105-011-0122-2
- Taati, M., Moghadasi, M., Dezfoulian, O., Asadian, P. (2016) Effects of ghrelin on testicular ischemia/reperfusion-induced injury. Acta Med Iran. 54(1):33-38.
- Tuglu, D., Yuvanc, E., Yılmaz, E., Gencay, I.Y., Atasoy, P., Kisa, U., et al. (2012) The antioxidant effect of dexmedetomidine on testicular ischemia-reperfusion injury. Acta Cir Bras. 2015;30(6):414-21. https:// doi.org/10.1590/S0102-8650201500600000007
- Wei, S.M., Yan, Z.Z., Zhou, J. (2011) Protective effect of rutin on testicular ischemia-reperfusion injury. J pediatr Sur. 46(7):1419-24. PMID: 21763845 https://doi.org/10.1016/j.jpedg surg.2010.09.044
- Yuluğ, E., Türedi, S., Alver, A., Türedi, S., Kahraman, C. (2013) Effects of resveratrol on methotrexate-induced testicular damage in rats. Sci World J. 2013:489659. https://doi.org/10.1155/2013/489659
- Zimmermann, M. (1983) Ethical guidelines for investigations of experimental pain in conscious animals. Pain. 16:109-110.

Online ISSN 2252-0554

مجله طب دامی ایران، ۱۳۹۷، دوره ۱۳، شماره ۳، ۳۱۳–۳۰۳

اثرات عصاره اکیناسه آ پورپورا بر آسیب ناشی از ایسکمی رپرفیوژن در بیضه موش صحرایی

صادق معتمدی'، احمد اصغری ۱۰ علیرضا جهاندیده ۱، غلامرضا عابدی ۱، پژمان مرتضوی ۲
۱ بخش جراحی دامپزشکی، واحد علوم و تحقیقات، دانشگاه آزاد اسلامی، تهران، ایران ۲ بخش پاتولوژی دامپزشکی، واحد علوم و تحقیقات، دانشگاه آزاد اسلامی، تهران، ایران

(دریافت مقاله: ۱۴ بهمن ماه ۱۳۹۷، پذیرش نهایی: ۲۸ فروردین ماه ۱۳۹۸)

چکیده

زمینهٔ مطالعه: ایسکمی رپرفیوژن در بیضه یکی از شرایط ناباروری در مردان است که در طی آسیب ناشی از اکسیداسیون اتفاق می افتد. عصاره گیاه اکیناسه دارای اثرات آنتی اکسیدانی و محافظتی می باشد.

هدف: مطالعه حاضر بمنظور بررسی اثرات عصاره اکیناسه اثرات عصاره بر آسیب ناشی از ایسکمی رپرفیوژن در بیضه موش صحرایی می باشد.

روش کار: در این مطالعه ۵۰ ســر موش بالغ نژاد ویســتار بطور تصادفی به ۵ گروه آزمایشی تقسیم شد: گروه اول کنترل، گروه دوم، ۲ ساعت اسیکمی و ۲۴ ساعت ایسکمی که ۱ ساعت پس از ایجاد ایسکمی به موش ها عصاره اکیناسه (۲۵ میلی گرم/کیلوگرم) بصورت داخل صفاقی تزریق شـــد و ســپس ۲۴ ساعت رپرفیوژن انجام شد. گروه های ۴ و ۵ مشابه آزمایش سوم بود و موش ها با سطوح ۵۰ و ۱۰۰ میلی گرم/کیلوگرم عصاره اکیناسه را دریافت کردند. پس از ۲۴ ساعت، بیضه چپ جدا و برای ارزیابی هیستولوژی و مقادیر آنزیم های سوپراکسیددسموتاز، مالون دی آلدهید، گلوتاتیون پراکسیداز مورد استفاده قرار گرفت.

نتایج: با توجه به نتایج بدست آمده، سطوح مالون دی آلدهید بطورمعنی داری در موش های دچار ایسکمی ریپرفیوژن افزایش پیدا کرد $(P < \cdot / \cdot \delta)$ در حالی که عصاره اکیناسه بطور وابسته به دوز موجب کاهش مالون دی آلدهید شد $(P < \cdot / \cdot \delta)$. ایسکمی رپرفیوژن تجربی موجب کاهش فعالیت سوپرااکسیددسموتاز و گلوتاتیون پراکسیداز در مقایسه با گروه کنترل شد $(P < \cdot / \cdot \delta)$. ترریق عصاره اکیناسه $(S < \cdot \delta)$ در منایع با گروه کنترل شد (قارت کرد و مقایسه با گروه کنترل شد (قارت کرد و مقایسه با گروه کنترل نداشت $(P < \cdot / \cdot \delta)$. در موش های دچار ایسکمی رپرفیوژن لوله های اسپرم ساز تخریب شده و اسپرماتوسیت کمی دیده شد. عصاره اکیناسه $(S < \cdot \delta)$ میلی گرم/کیلوگرم) موجب بهبود شاخص های بیضه به همراه توبول های سیمنی فروس و اسپرماتوسیت در مقایسه با گروه ایسکمی رپرفیوژن شد.

نتیجه گیری نهایی: نتایج پیشنهاد دهنده این بود که عصاره اکیناسه اثرات محافظتی در مقابل ایسکمی پرفیوژن بیضه دارد.

واژههای کلیدی:

اكيناسه آ پورپورا، ايسكمي رپرفيوژن، موش صحرايي